

LABRUM GLENOIDALE

Rouchal M., Vališ P., Hořák J.

Ortopedická klinika FN Brno

Přednosta: Doc. MUDr. Martin Repko, PhD.

LABRUM GLENOIDALE



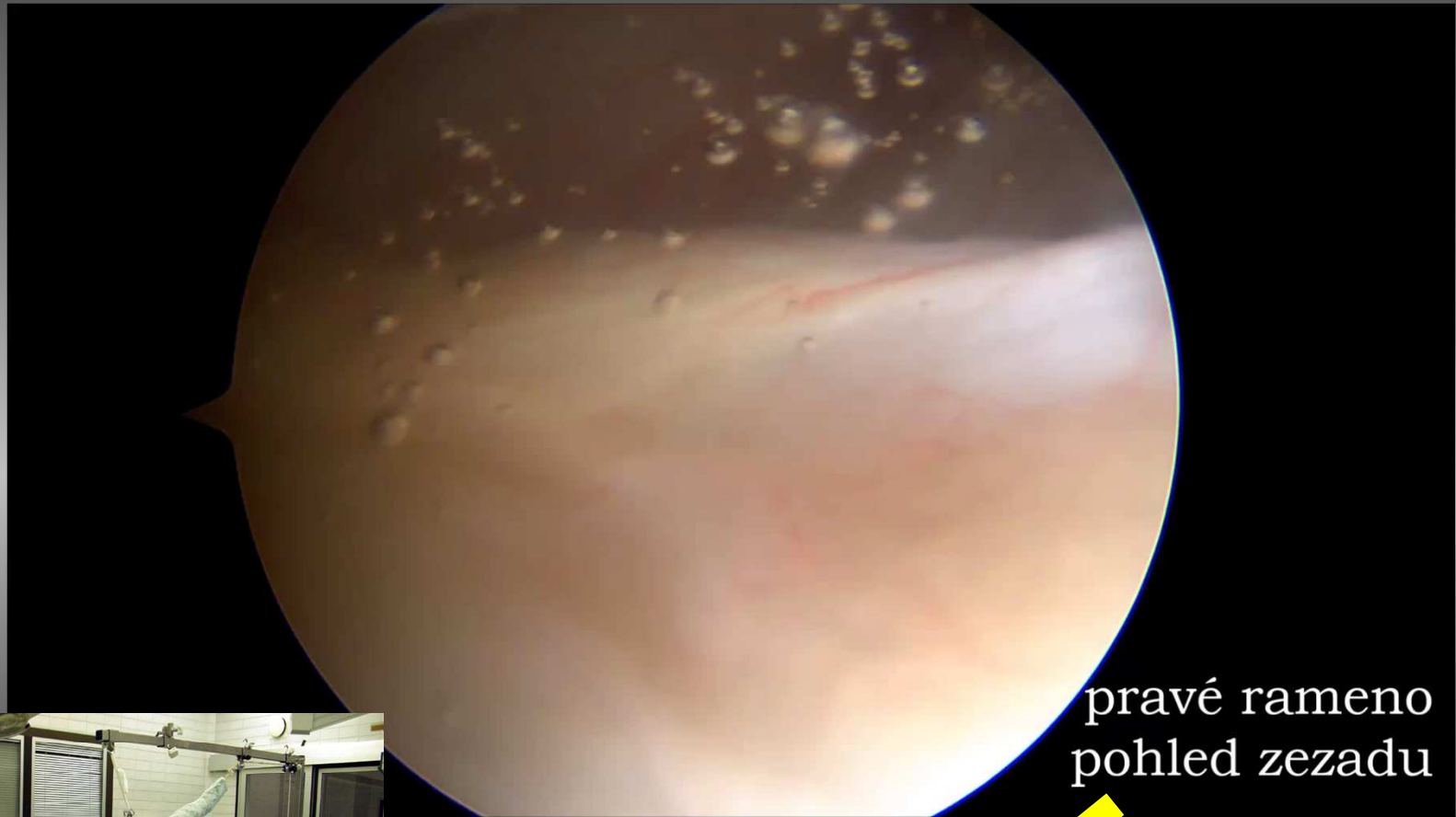

pravé rameno
pohled zezadu



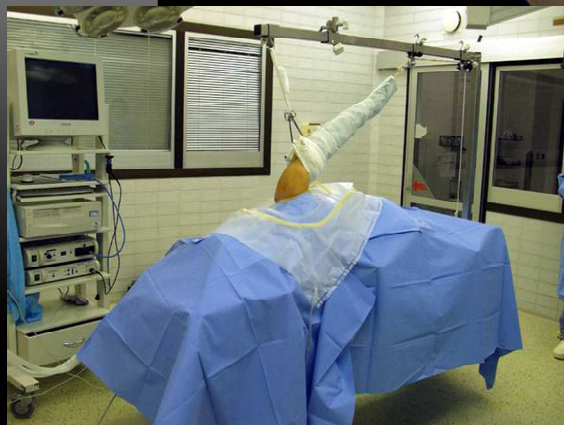

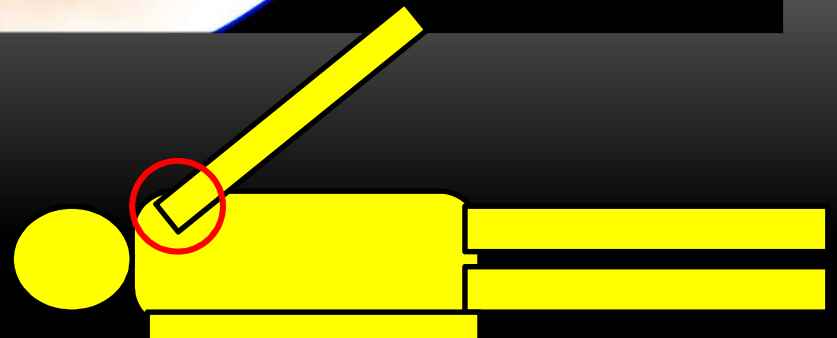

Anatomické varianty labra



sublabrální recesus



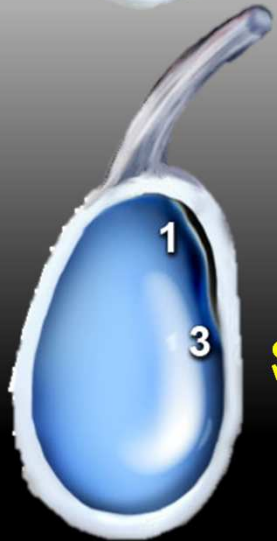

sublabrální foramen

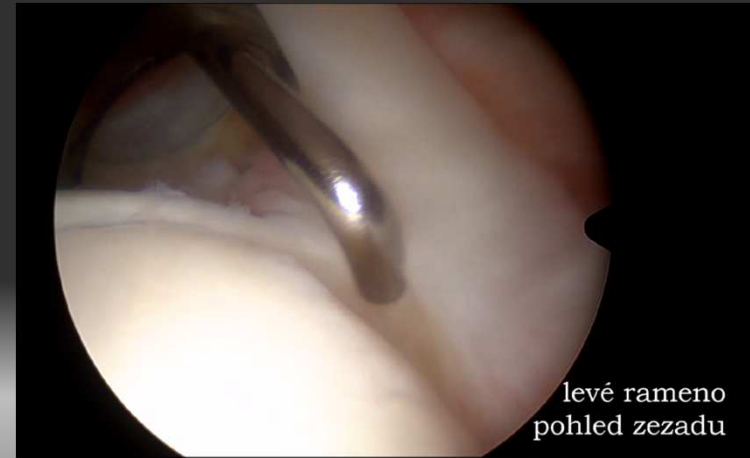

levé rameno
pohled zezadu



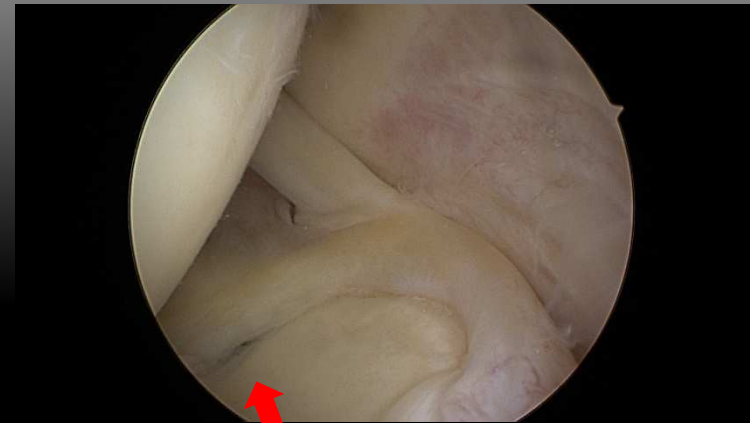

Anatomické varianty labra

sublabrální recesus & foramen

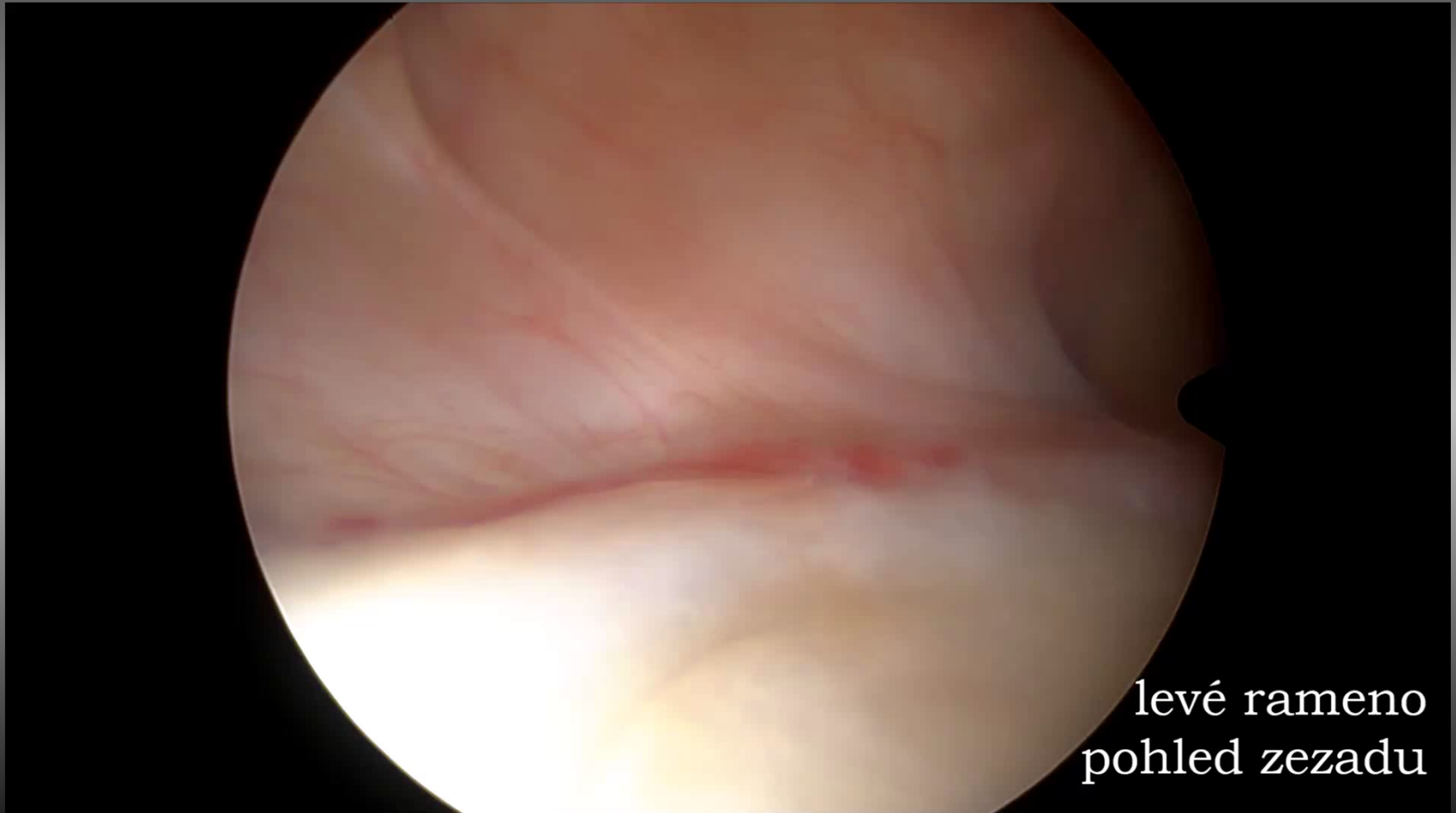

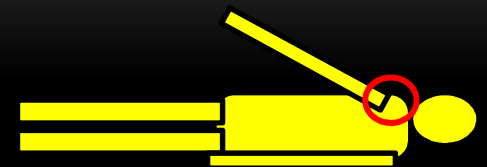

Anatomické varianty labra

- Bufordův komplex

Buford
complex



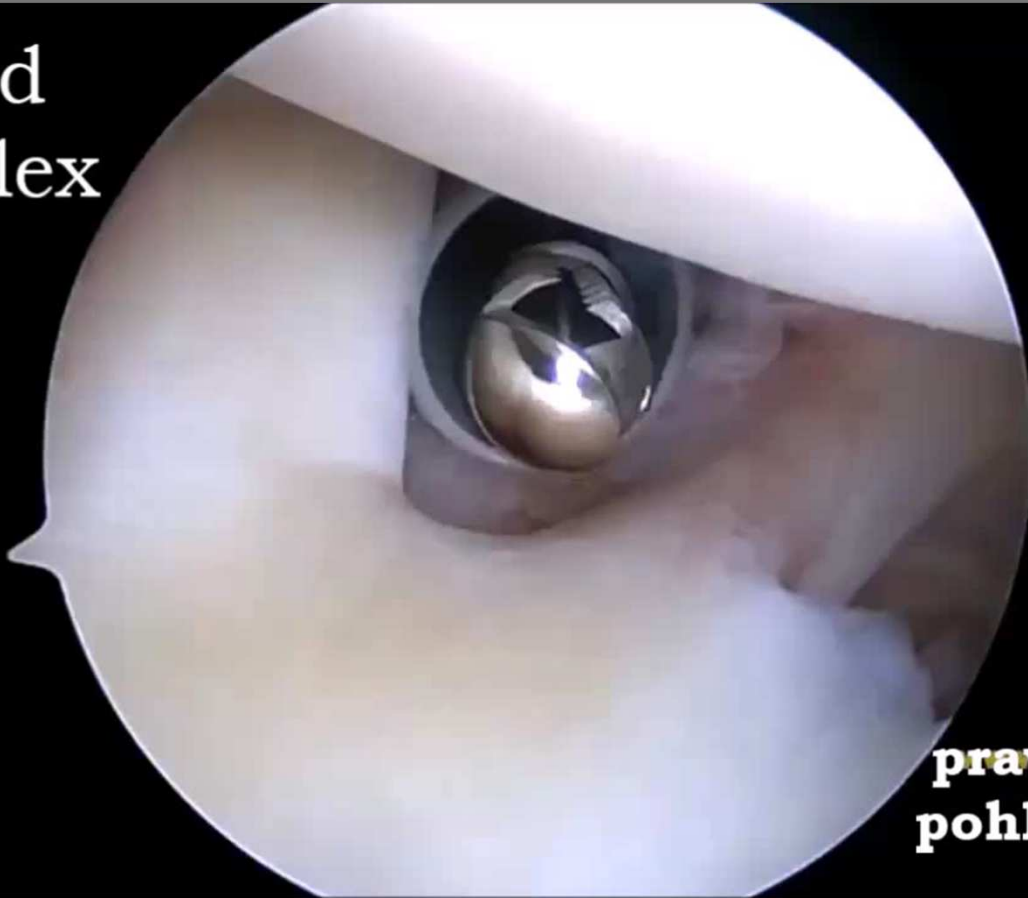

pravé rameno
pohled zezadu



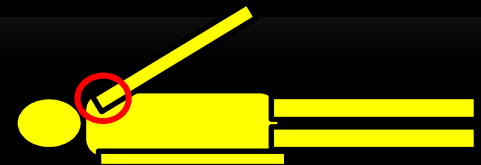

SLAP lesion



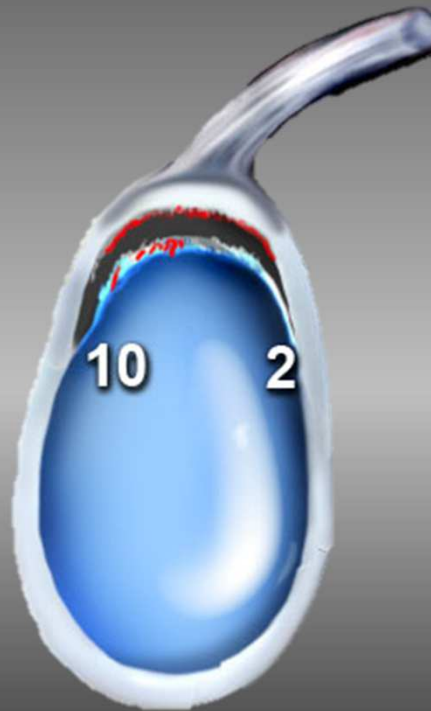

SLAP 1



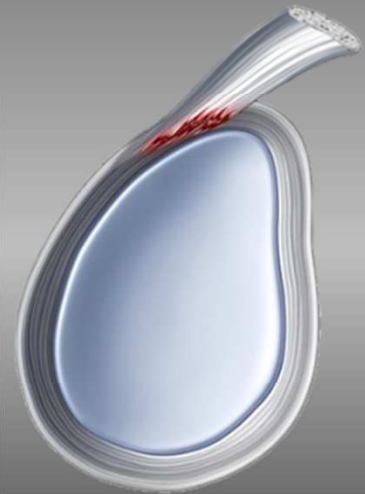

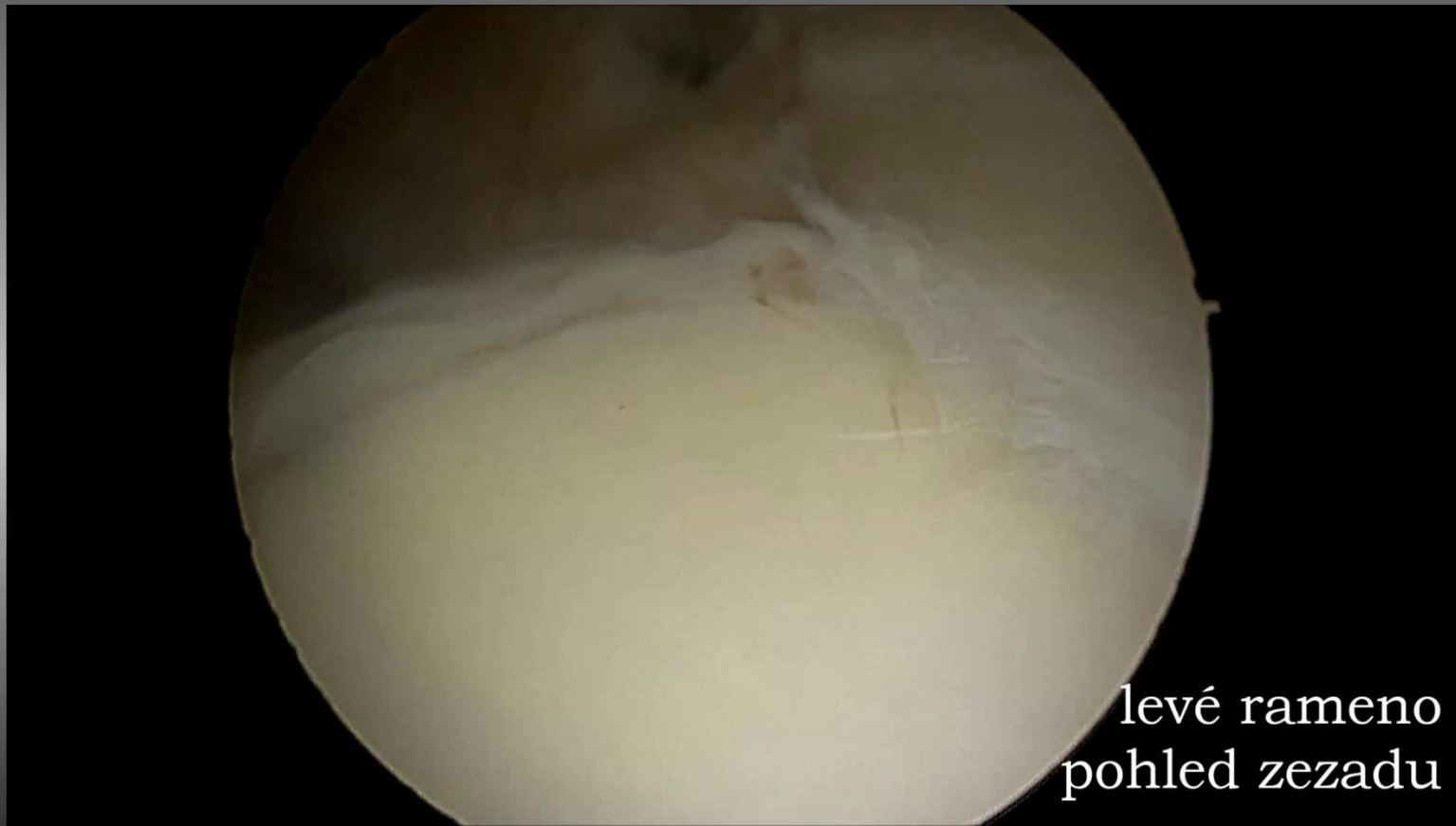

levé rameno
pohled zezadu



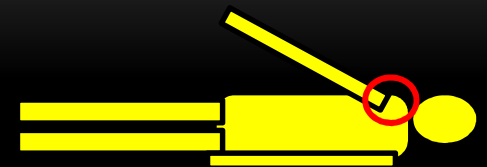

SLAP 2



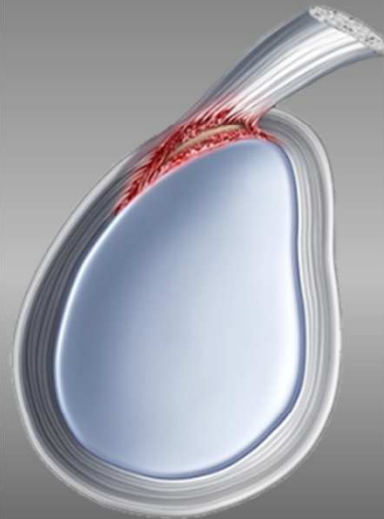

SLAP 2



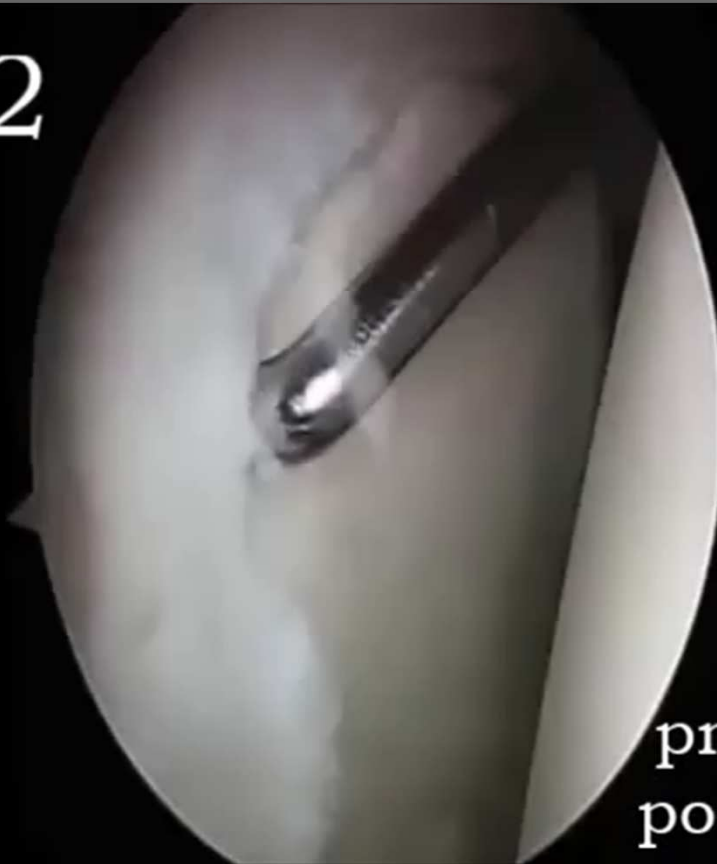

pravé rameno
pohled zezadu



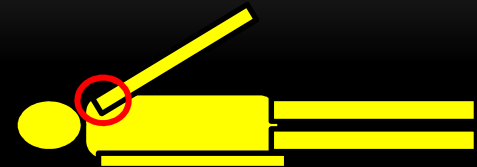

SLAP 3



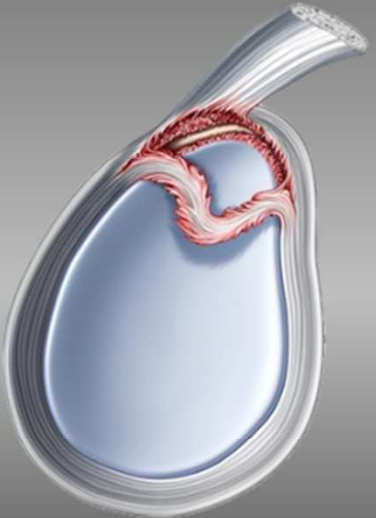

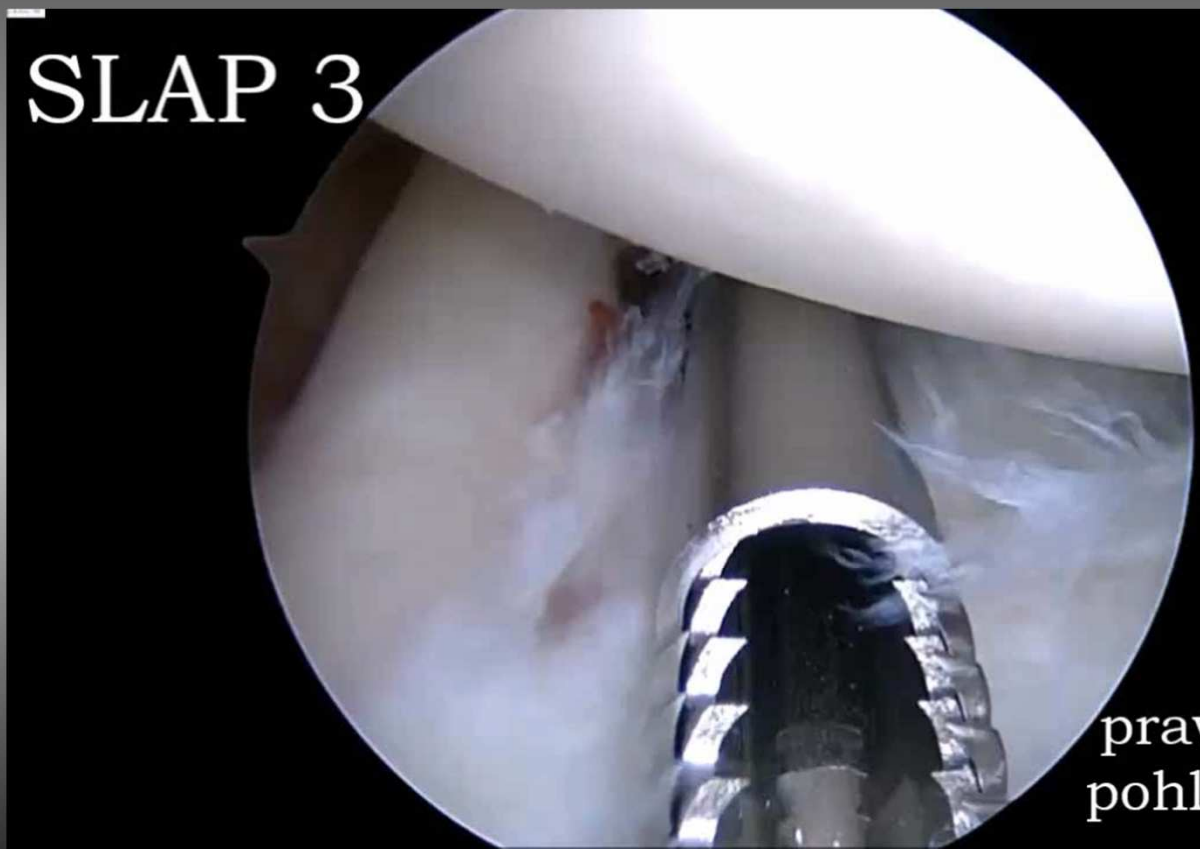

pravé rameno
www.DrDonBuford.com
pohled zezadu



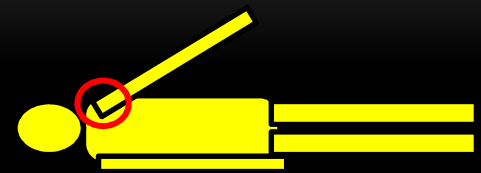

SLAP 4



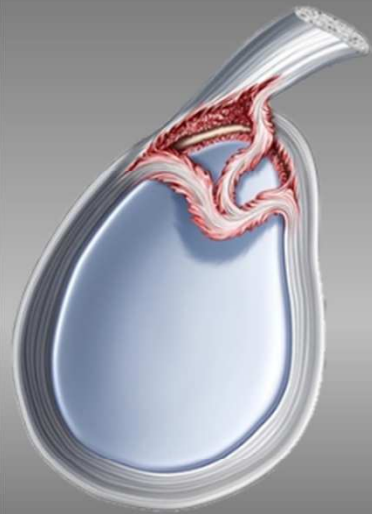

SLAP 4

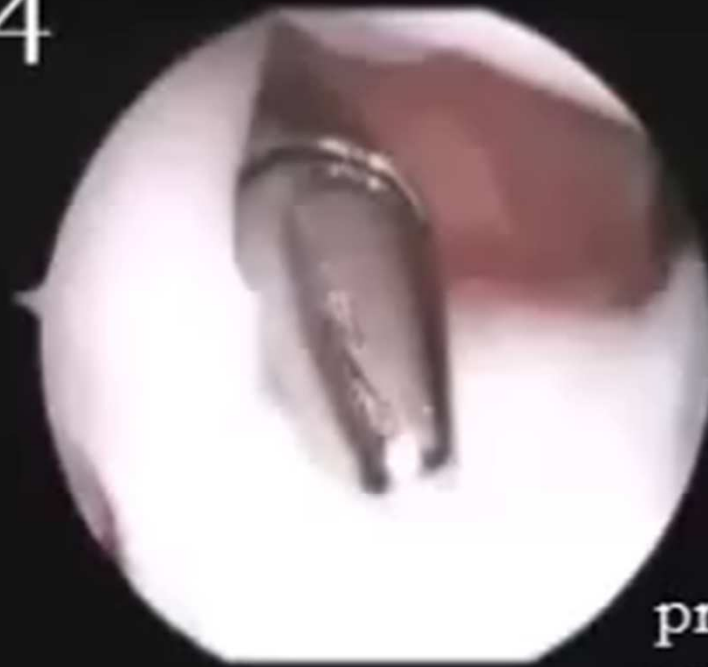

pravé rameno
pohled zezadu

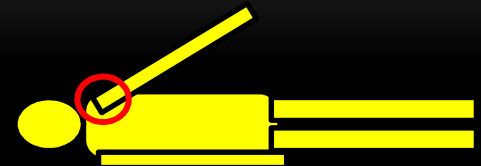

SLAP

Hill-Sachs



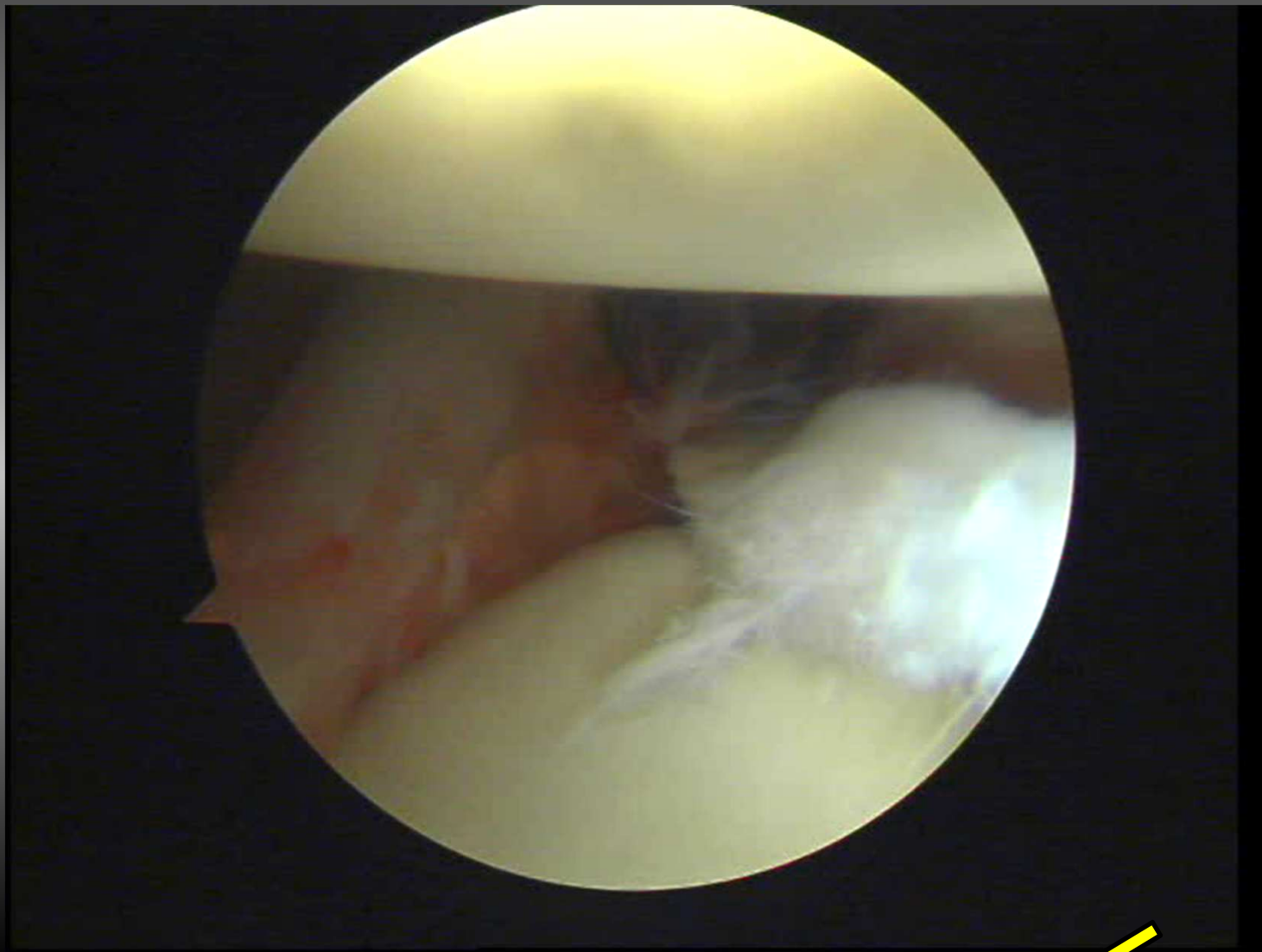

Bankartova leze



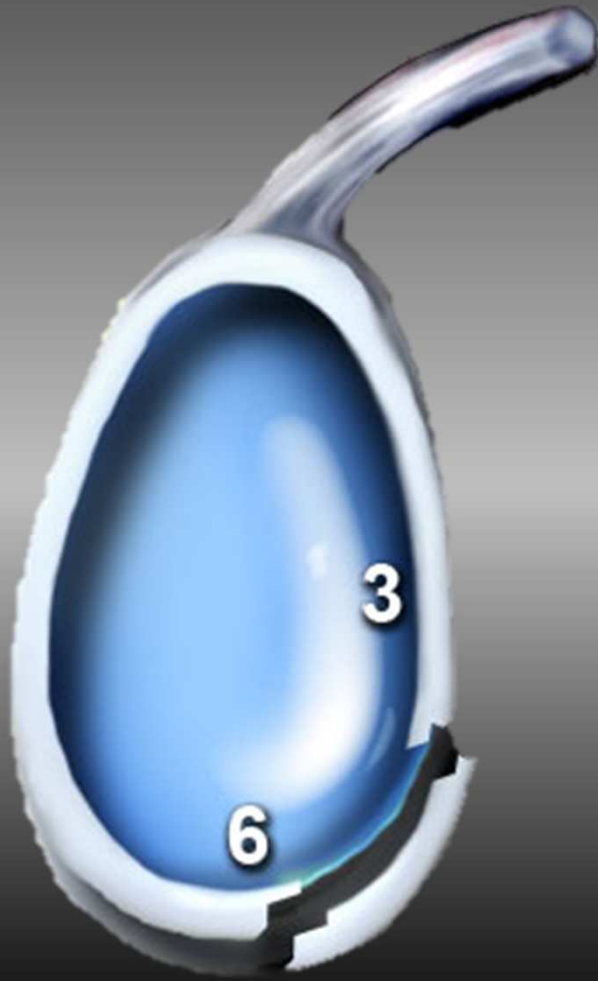

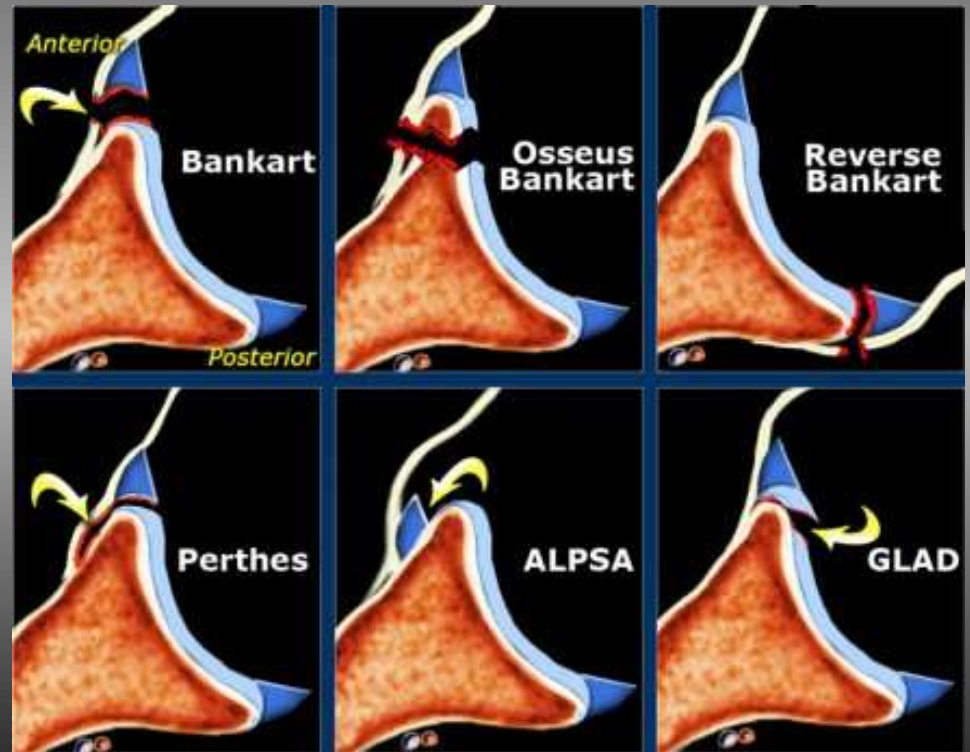

Bankartova leze



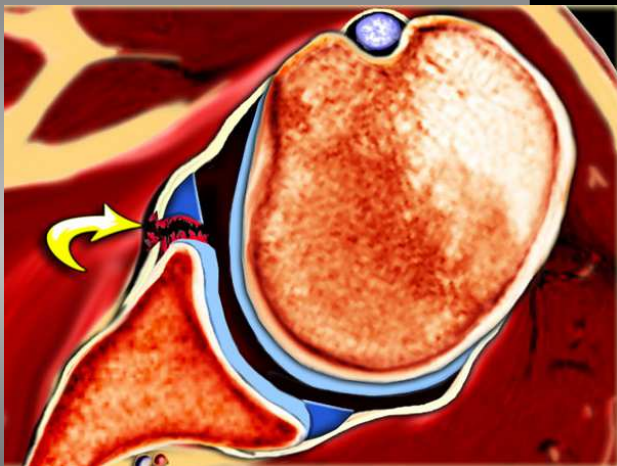

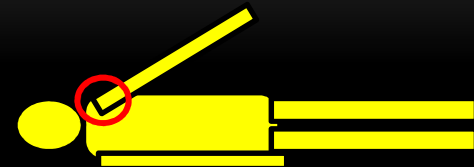

kostěnná Bankartova leze



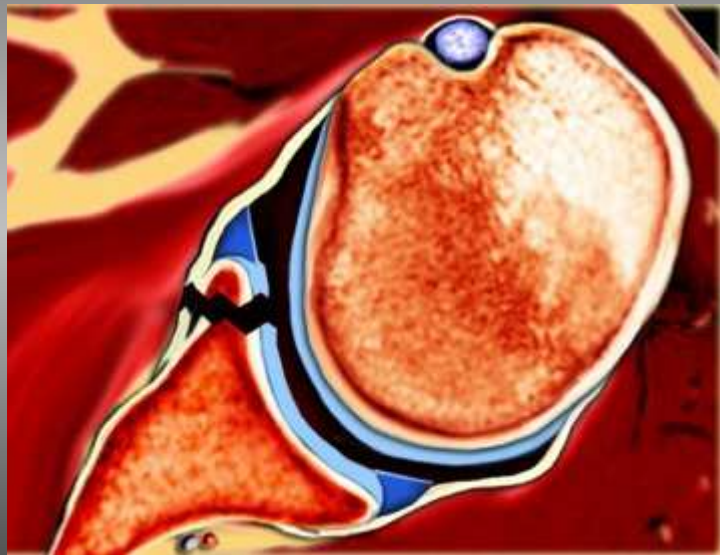

19.02.2015
10:45:39
1 Sn 7



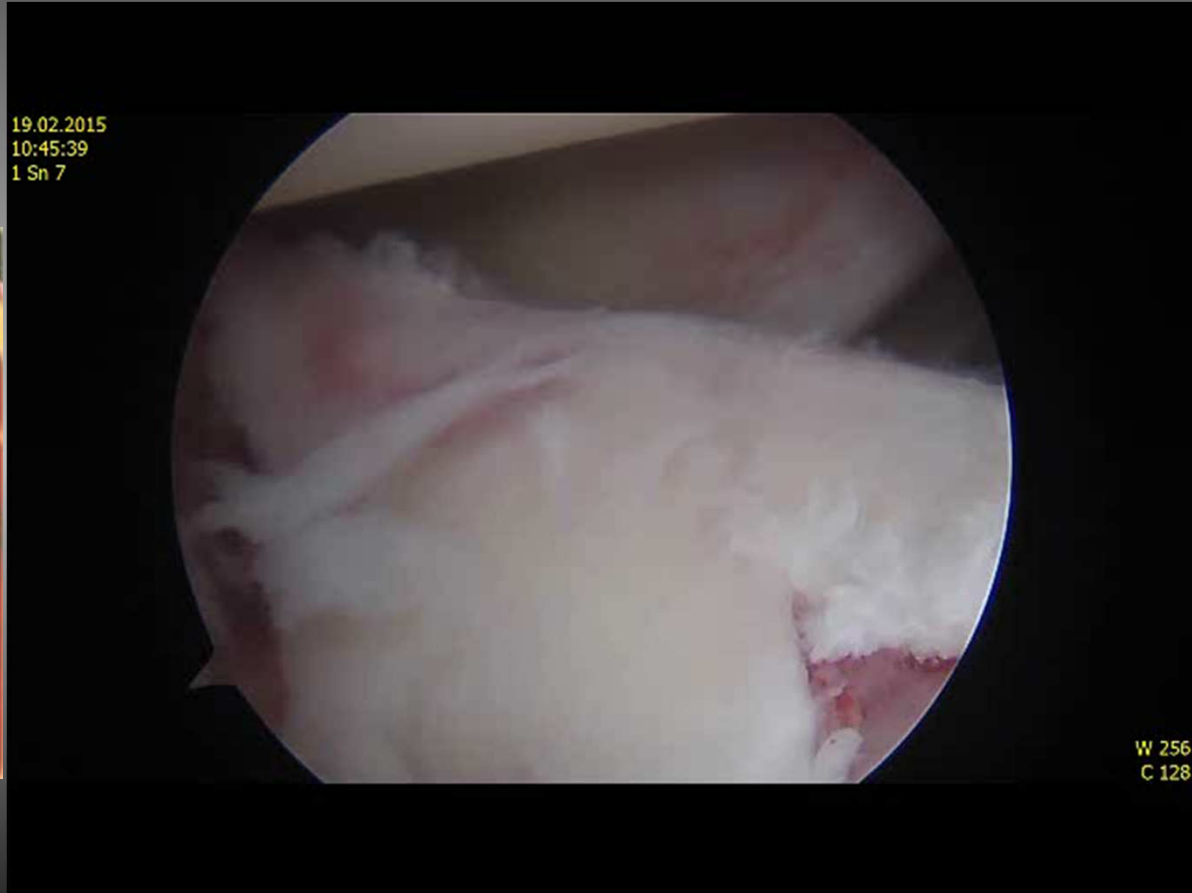

W 256
C 128



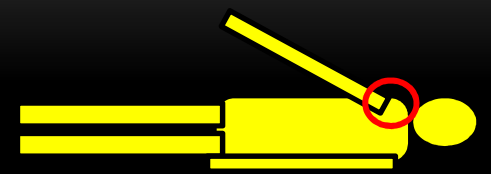

Perthesova leze



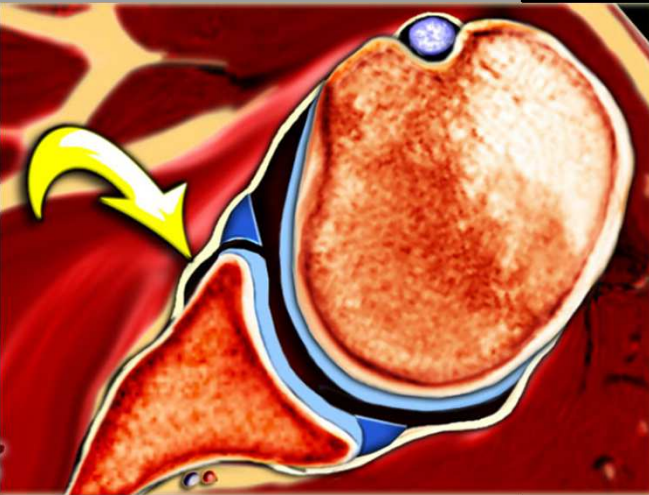

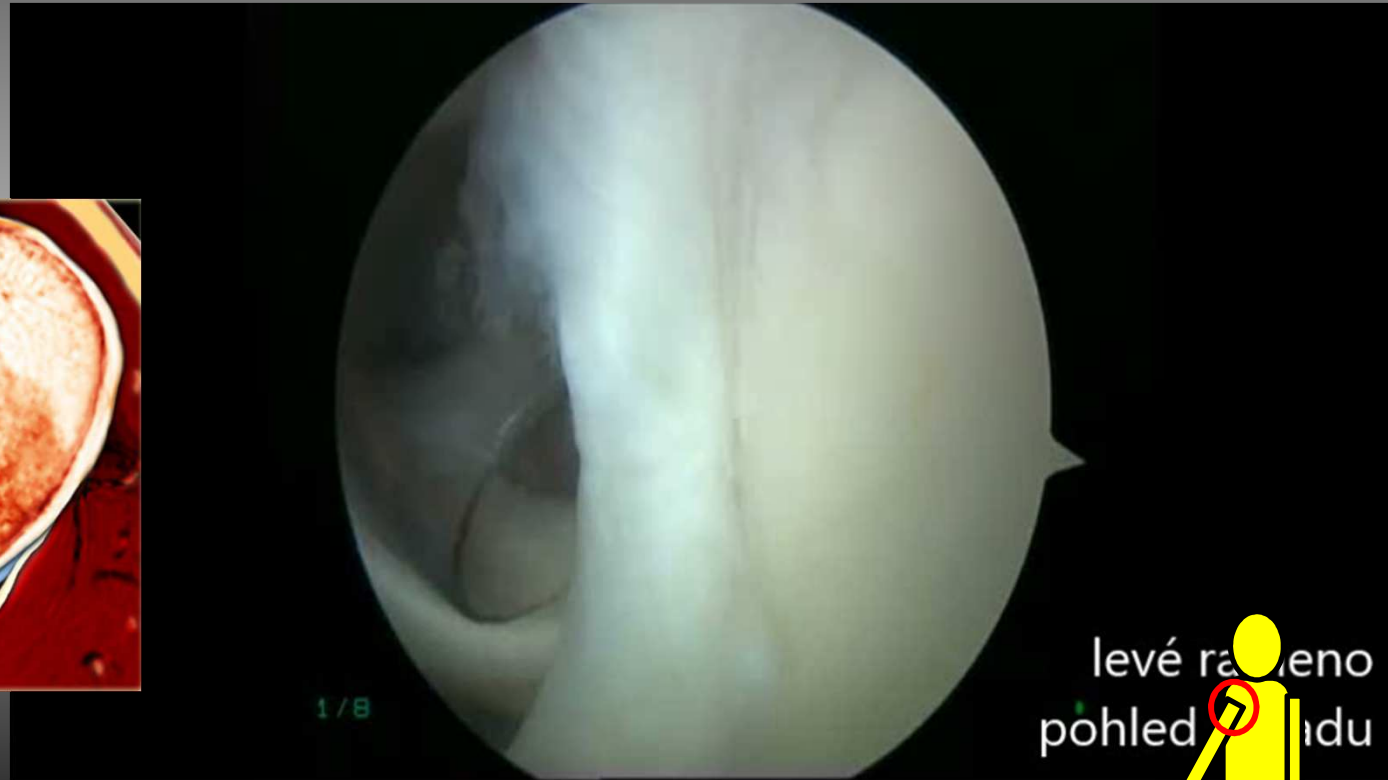

levé rameno
pohled  du

ALPSA

Anterior Labral Periosteal Sleeve Avulsion



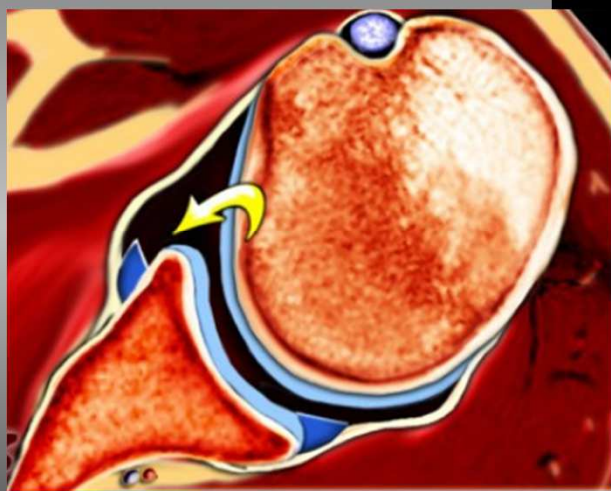

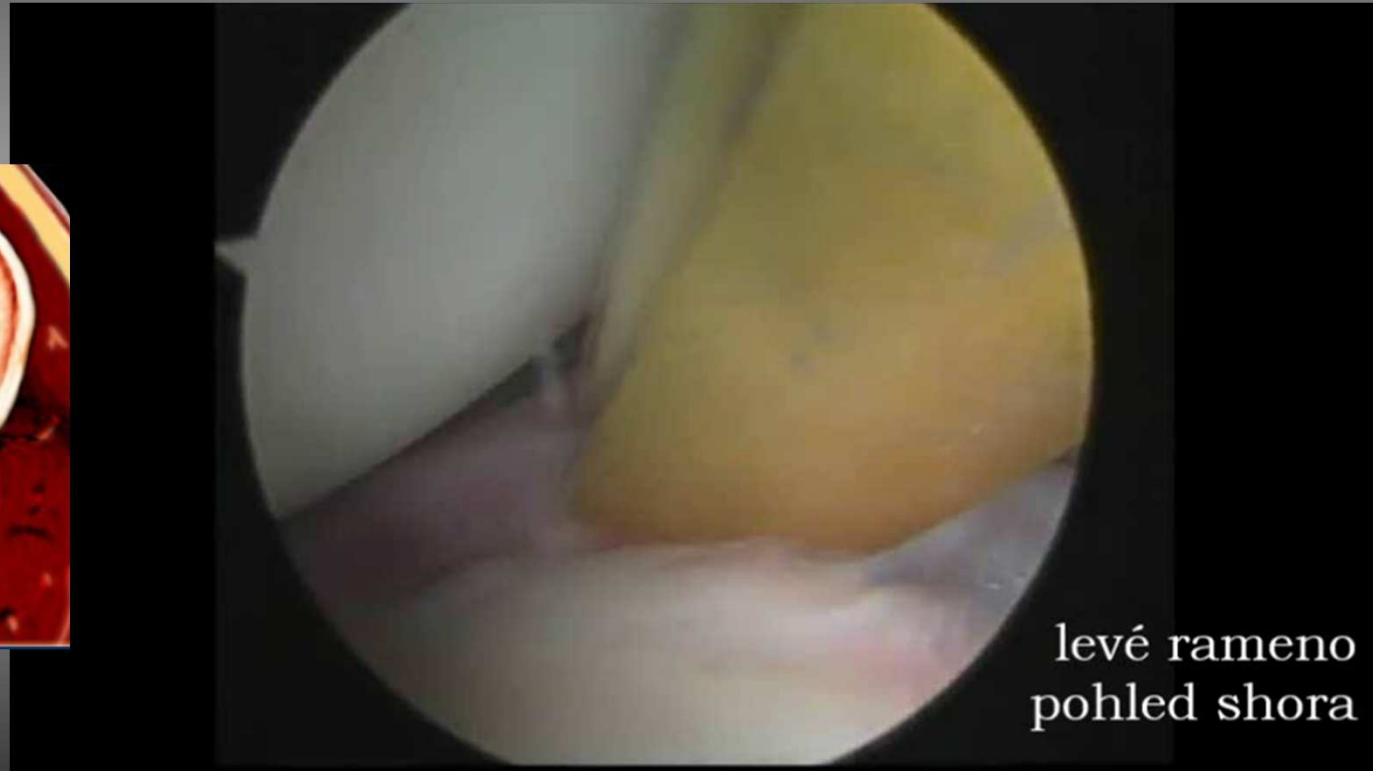

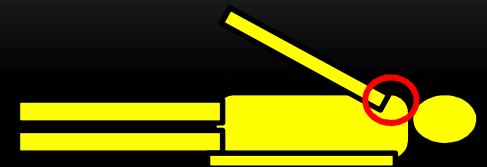

reversní Bankartova leze

03.05.2013
10:36:07
1 Sn 2

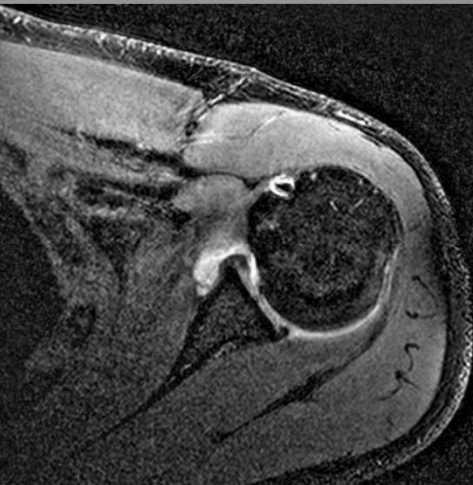

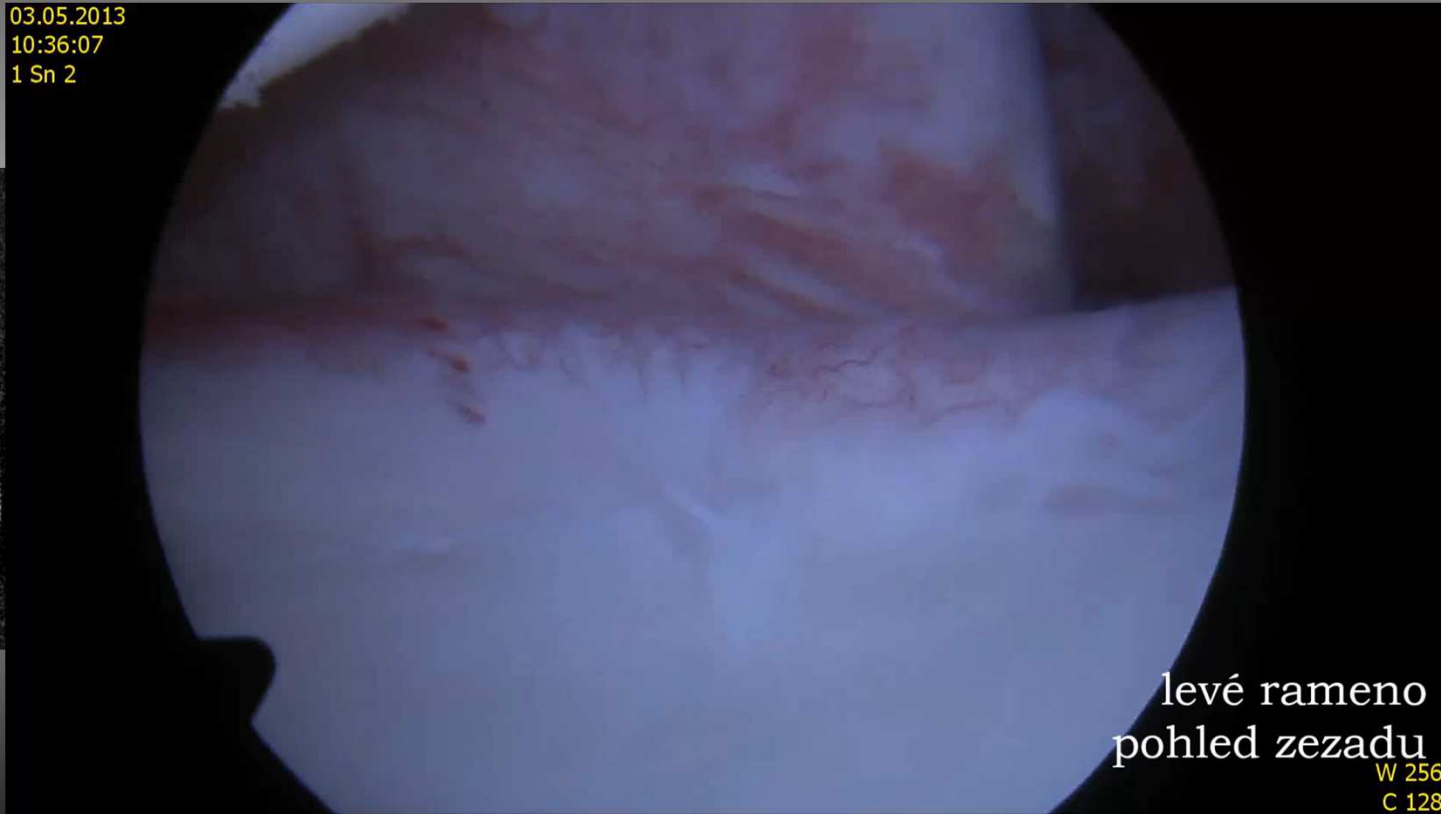

levé rameno
pohled zezadu

W 256
C 128



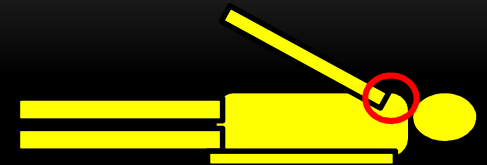

stabilizace sec. Bankart



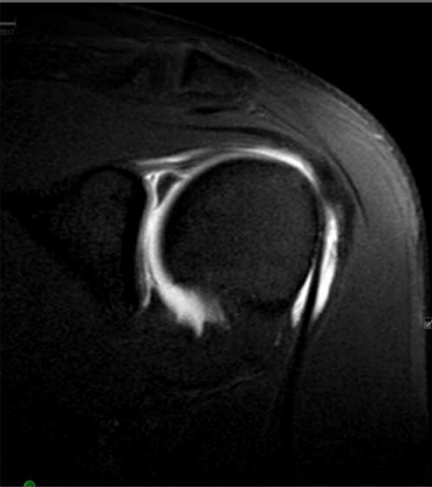

levé rameno
pohled zezadu

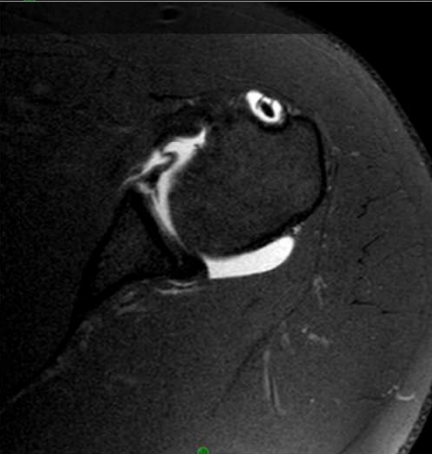

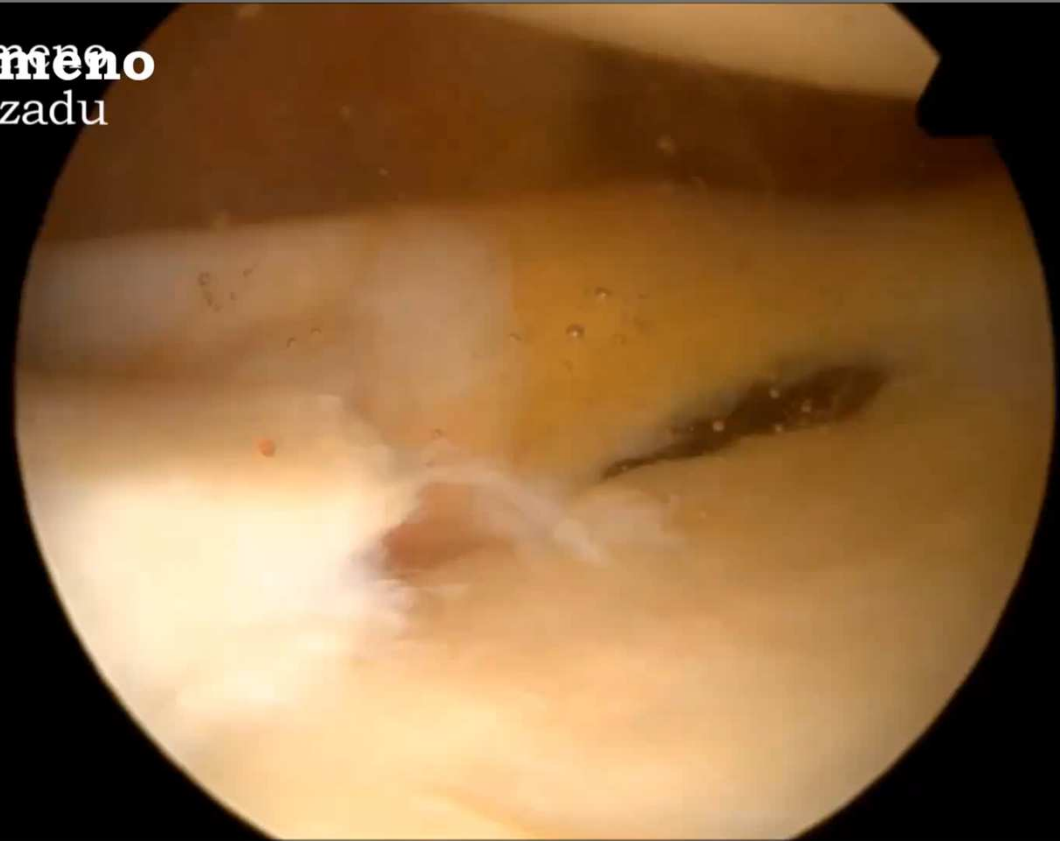

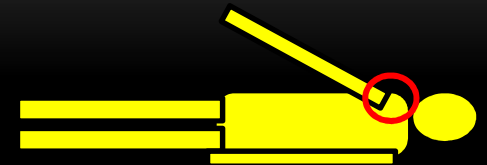

tenotomie LHBT

TERAPIE



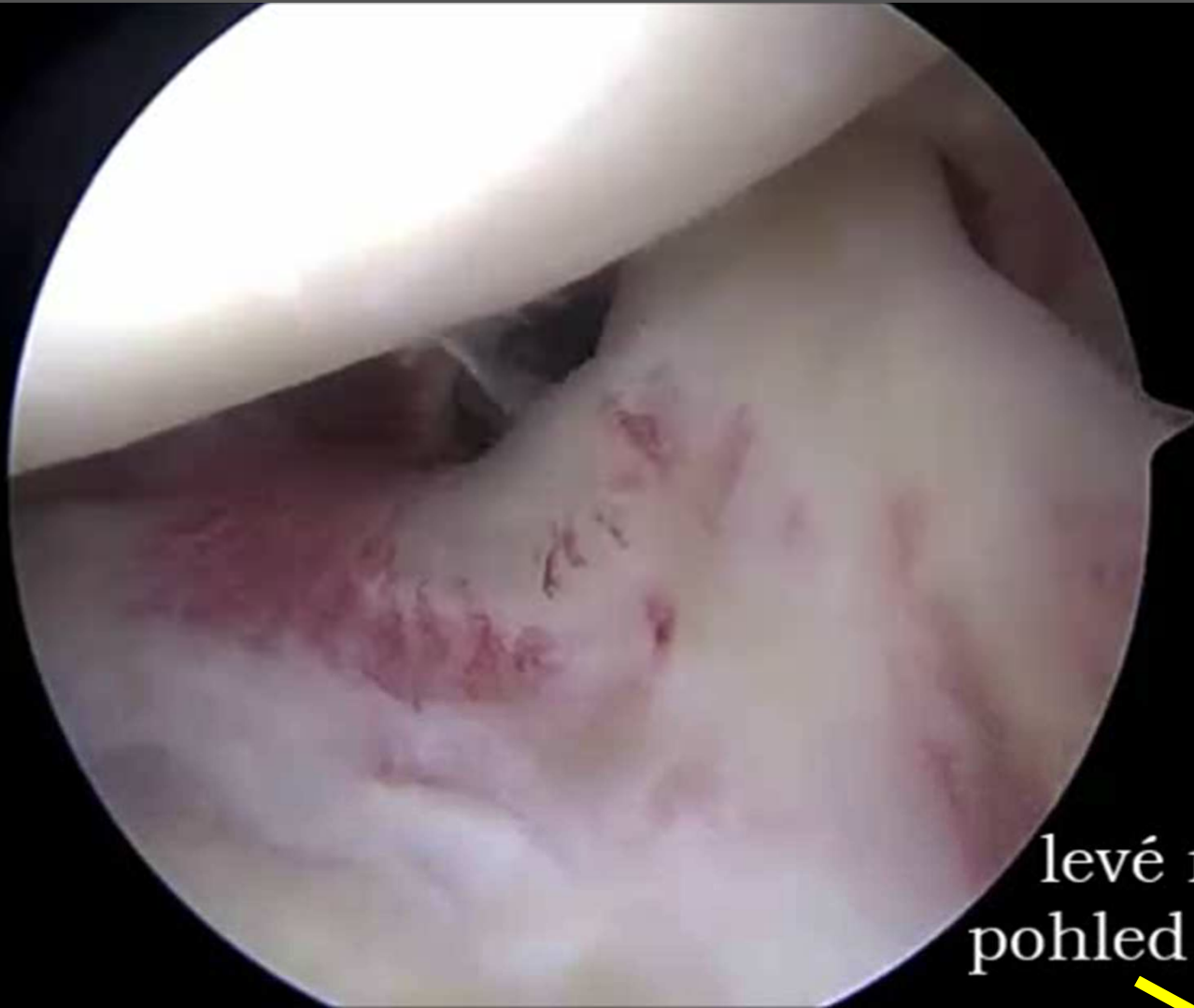

levé rameno
pohled zezadu





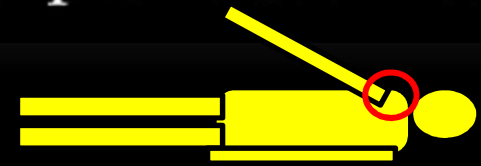

Děkuji